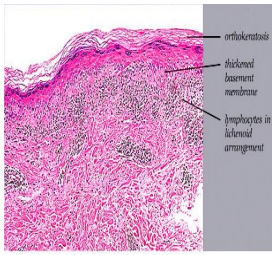

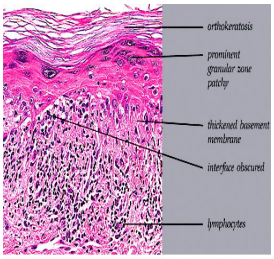

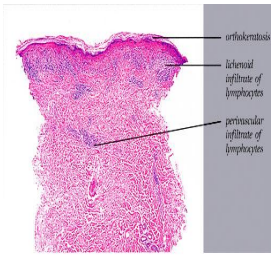

Lichenoid discoid lupus erythematosus = الحزازانية القرصية الحمامية الذئبة

orthokeratosis
thickened basement membrane
lymphocytes in lichenoid arrangement

orthokeratosis
prominent granular zone patchy
thickened basement membrane
interface obscured
lymphocytes

orthokeratosis
lichenoid infiltrate of lymphocytes
perivascular infiltrate of lymphocytes

1 / 1