



secondary livedo reticularis on the buttocks and thighs in a woman who had cerebrovascular thrombosis. This is an example of Sneddon syndrome.



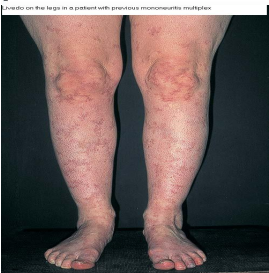

livedo on the legs in a patient with pre-eclampsia multiplex