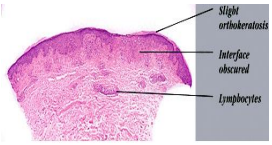
Slight orthokeratosis
Interface obscured
Lymphocytes

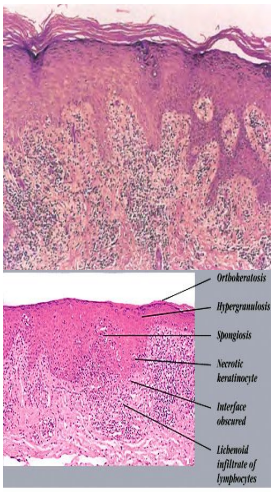
Orthokeratosis
Hypergranulosis
Spongiosis
Necrotic keratinocyte
Interface obscured
Lichenoid infiltrate of lymphocytes

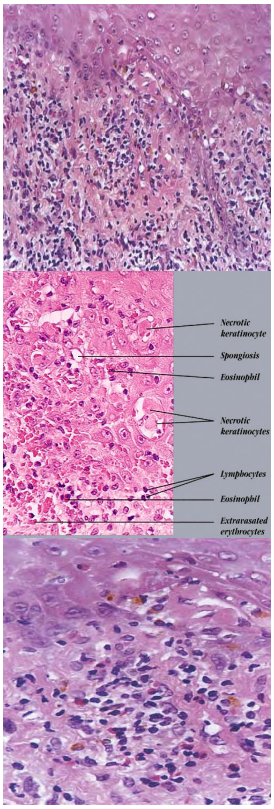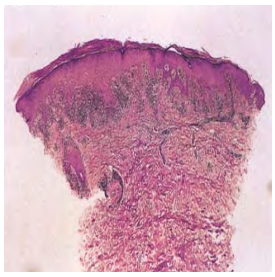
Necrotic keratinocyte
Spongiosis
Eosinophil
Necrotic keratinocytes
Lymphocytes
Eosinophil
Extravasated erythrocytes