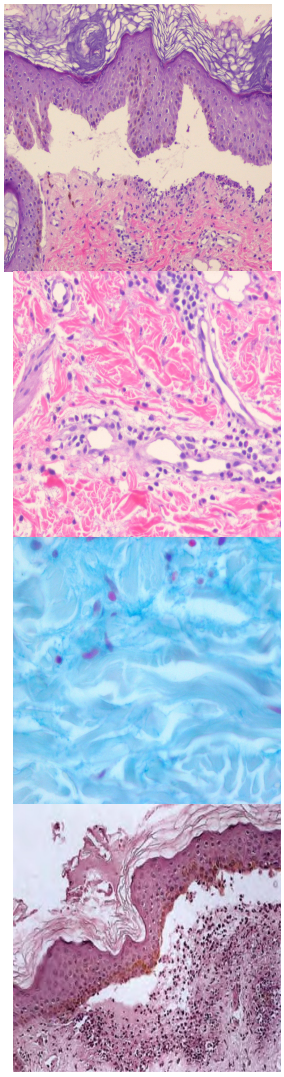

Bullous lupus erythematosus = الفقاعية الحمامية الذئبة

1 / 17

Bullous lupus erythematosus = الفقاعية الحمامية الذئبة

Bullous Systemic Lupus Erythematosus

2 / 17

Bullous lupus erythematosus = الفقاعية الحمامية الذئبة

Vesicles and bullae may. develop in patients with SLE. In contrast to dermatitis herpetiform is, the lesion

3 / 17

Bullous lupus erythematosus = الفقاعية الحمامية الذئبة

▯

4 / 17

Bullous lupus erythematosus = الفقاعية الحمامية الذئبة

Histopathology .

Three histologic patterns have been identified in such lesions. The first is striking basal layer vacuolizati

5 / 17

Bullous lupus erythematosus = الفقاعية الحمامية الذئبة

cases are said to have a small-vessel, neutrophil-rich leukocytoclastic vasculitis beneath the blister. Hist

6 / 17

Bullous lupus erythematosus = الفقاعية الحمامية الذئبة

IF Testing. In all reported cases, IgG *in situ* and C3 are deposited at the epidermal basemen *in situ*

7 / 17

Bullous lupus erythematosus = الفقاعية الحمامية الذئبة

A salt-split skin preparation using patient serum reveals localization to the split floor, as in EBA . As well

Ultrastructural Study

8 / 17

Bullous lupus erythematosus = الفقاعية الحمامية الذئبة

. Immunoelectron microscopic examination reveals electron-dense deposits of Ig

9 / 17

Bullous lupus erythematosus = الفقاعية الحمامية الذئبة

10 / 17

Bullous lupus erythematosus = الفقاعية الحمامية الذئبة

to SLE .

11 / 17

Bullous lupus erythematosus = الفقاعية الحمامية الذئبة

cases are said to have a small-vessel, neutrophil-rich leukocytoclastic vasculitis beneath the blister. Hist

12 / 17

Bullous lupus erythematosus = الفقاعية الحمامية الذئبة

13 / 17

Bullous lupus erythematosus = الفقاعية الحمامية الذئبة

IF Testing. In all reported cases, IgG and C3 are deposited *in situ* at the epidermal basement *in situ*

14 / 17

Bullous lupus erythematosus = الفقاعية الحمامية الذئبة

A salt-split skin preparation using patient serum reveals localization to the split floor, as in EBA . As well

dermis in an identical location to the antibody in EBA.

15 / 17

Bullous lupus erythematosus = الفقاعية الحمامية الذئبة

16 / 17

Bullous lupus erythematosus = الفقاعية الحمامية الذئبة

17 / 17